

Patient Name MRS. BABITA SINGH	Client Name Star Hospital	Specimen Received 20/03/2017
Age/Sex 30/F		Specimen Type Tissue
Patient ID 011703200216	Client Code MOLQ1255CM	Collection Date 20/03/2017
Specimen ID MOLQ/B-185/17	Ref. Doctor DR. PRITI THAKRAL	Report Date 25/03/2017

SURGICAL PATHOLOGY REPORT

Fallopian tube.

DIAGNOSIS

FALLOPIAN TUBE CONFIRMED AND UNREMARKABLE.



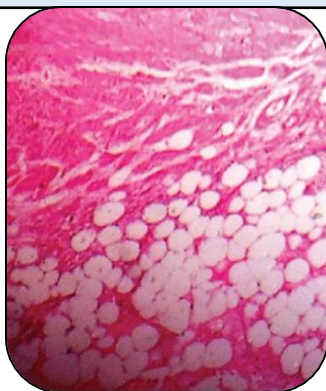

SPECIMEN

Fallopian tube.

GROSS

1) Received 1x1cm greyish white tissue piece.

Microscopy

1) Section examined shows tubal lining epithelium and wall.

Note : All biopsy specimen will be stored for 15 (fifteen)days, block and slides for 5(five) years only from the time of receipt at the laboratory. No request ,for any of the above ,will be entertained after the due date.

Reference

- i) Rosai and Ackerman's Surgical Pathology.
- ii) Modern Surgical Pathology.

A handwritten signature in black ink, appearing to read 'Gulshan', written over a white rectangular background.

Gulshan Yadav, MD
Consultant Pathologist

Report generated at MolQ Laboratory, Gurgaon