

Patient Name	MRS. GAURI	Client Name	Kriti Hospital	Specimen Received	21/03/2017
Age/Sex	28/F	Client Code	MOLQ1112CM	Specimen Type	Tissue
Patient ID	011703210147	Ref. Doctor		Collection Date	21/03/2017
Specimen ID	MOLQ/B-195/17			Report Date	25/03/2017

SURGICAL PATHOLOGY REPORT

Dermoid cyst , Right Ovarian Cyst

DIAGNOSIS

DERMOID CYST.

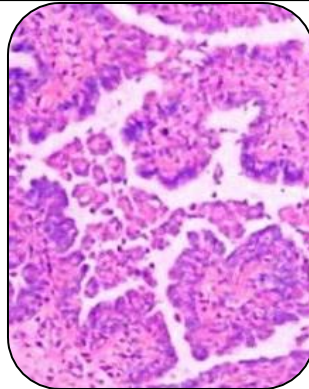

SPECIMEN:

Right Ovarian Cyst

GROSS :

- 1) Received 5x5.7cm long cystic tissue piece.
- 2) Cut section shows cheesy necrotic material with hair.

Microscopy

- 1) Section examined shows fibrocollagenous tissue, glands, keratin flakes, blood vessels.
- 2) No granuloma and no malignant cells seen.

Note : All biopsy specimen will be stored for 15 (fifteen)days, block and slides for 5(five) years only from the time of receipt at the laboratory. No request ,for any of the above ,will be entertained after the due date.

Reference

- i) Rosai and Ackerman's Surgical Pathology.
- ii) Modern Surgical Pathology.

Gulshan Yadav, MD
Consultant Pathologist