

Patient Name	MISS. REKHA YADAV	Client Name	City Diagnostics	Specimen Received	20/03/2017
Age/Sex	22/F	Client Code	MOLQ1214P	Specimen Type	Tissue
Patient ID	011703200093	Ref. Doctor		Collection Date	20/03/2017
Specimen ID	MOLQ/B-184/17			Report Date	25/03/2017

SURGICAL PATHOLOGY REPORT

Hyperkerototic Lesion , Scalp Swelling

DIAGNOSIS

HYPERKEROTOTIC LESION.

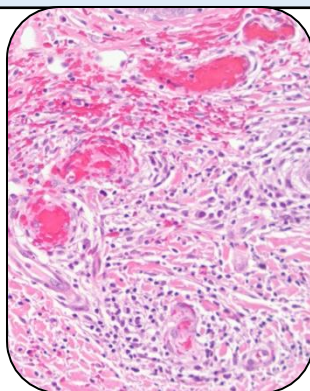

SPECIMEN

Scalp Swelling

GROSS

1) Received 1x1cm greyish white tissue pieces.

Microscopy

- 1) Section examined shows Squamous lining epithelium with hyperkeratosis and dermis shows glands with hair follicle.
- 2) No granuloma and no malignant cells seen.

Note : All biopsy specimen will be stored for 15 (fifteen)days, block and slides for 5(five) years only from the time of receipt at the laboratory. No request ,for any of the above ,will be entertained after the due date.

Reference

- i) Rosai and Ackerman's Surgical Pathology.
- ii) Modern Surgical Pathology.

A handwritten signature in black ink, appearing to read 'Gulshan', is written over a light-colored rectangular background.

Gulshan Yadav, MD
Consultant Pathologist