

<b>Patient Name</b>	MR. RAMAN KUMAR	<b>Client Name</b>	MolQ Collection Centre,	<b>Specimen Received</b>	17/03/2017
<b>Age/Sex</b>	37/M		UNA	<b>Specimen Type</b>	Tissue
<b>Patient ID</b>	011703170084	<b>Client Code</b>	MOLQ1192P	<b>Collection Date</b>	17/03/2017
<b>Specimen ID</b>	MOLQ/B-179/17	<b>Ref. Doctor</b>	K. C.LAB	<b>Report Date</b>	23/03/2017

## SURGICAL PATHOLOGY REPORT

### Hemorrhoids, Haemorrhoidal Mass.

#### DIAGNOSIS

**HEMORRHOIDS.**

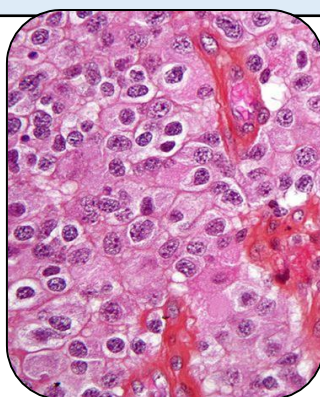

#### SPECIMEN

Haemorrhoids.

#### GROSS

1) Received small tissue 0.5x0.5cm greyish white [Autolyzed tissue].

#### Microscopy

- 1) Section examined shows submucosal glands fibrocollagenous tissue with blood vessels.
- 2) No granuloma and no malignant cells seen.

**Note :** All biopsy specimen will be stored for 15 (fifteen) days, block and slides for 5 (five) years only from the time of receipt at the laboratory. No request, for any of the above, will be entertained after the due date.

#### Reference

- i) Rosai and Ackerman's Surgical Pathology.
- ii) Modern Surgical Pathology.

**Gulshan Yadav, MD**  
Consultant Pathologist