

Patient Name	MRS. SONIA SAINI	Client Name	SBS Diagnostic Centre	Specimen Received	10/03/2017
Age/Sex	30/F	Client Code	MolQ1325CM	Specimen Type	Tissue
Patient ID	011703100117	Ref. Doctor		Collection Date	10/03/2017
Specimen ID	MOLQ/B-168/17			Report Date	16/03/2017

SURGICAL PATHOLOGY REPORT

Leiomyoma, Uterine Fibroid

DIAGNOSIS

LEIOMYOMA.

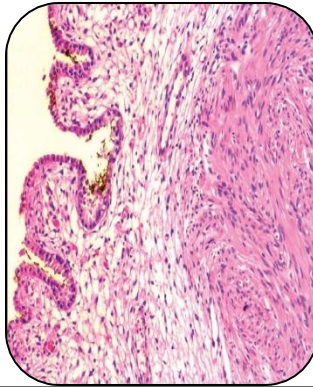

SPECIMEN

Uterine Fibroid

GROSS

- Received two tissue pieces 3x3.5cm and 1x1cm.

Microscopy

- Section examined shows interlacing muscle bundles.
- No granuloma and no malignant cells seen.

Note : All biopsy specimen will be stored for 15 (fifteen) days, block and slides for 5 (five) years only from the time of receipt at the laboratory. No request, for any of the above, will be entertained after the due date.

Reference

- Rosai and Ackerman's Surgical Pathology.
- Modern Surgical Pathology.

A handwritten signature in black ink, appearing to read 'Gulshan', written over a white rectangular background.

Gulshan Yadav, MD
Consultant Pathologist

Report generated at MolQ Laboratory, Gurgaon