

<b>Patient Name</b>	MRS. SUMITRA	<b>Client Name</b>	Lifeaid Wellness Centre	<b>Specimen Received</b>	04/03/2017
<b>Age/Sex</b>	38/F	<b>Client Code</b>	MOLQ1476CM	<b>Specimen Type</b>	Tissue
<b>Patient ID</b>	011703040265	<b>Ref. Doctor</b>		<b>Collection Date</b>	04/03/2017
<b>Specimen ID</b>	MOLQ/B-158/17			<b>Report Date</b>	09/03/2017

## SURGICAL PATHOLOGY REPORT

### Chronic Cervicitis , Uterus with cervix

#### DIAGNOSIS

**CHRONIC CERVICITIS.**

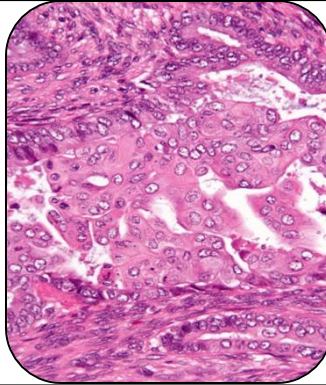

#### SPECIMEN

uterus with cervix

#### GROSS

1) Received 11x4.8cm uterus with cervix.

#### Microscopy

- 1) Section examined shows small endometrial glands in proliferative phase.
- 2) Myometrium shows muscle bundles.
- 3) Cervix shows squamous lining epithelium and inflammatory cells.

**Note :** All biopsy specimen will be stored for 15 (fifteen)days, block and slides for 5(five) years only from the time of receipt at the laboratory. No request ,for any of the above ,will be entertained after the due date.

#### Reference

- i) Rosai and Ackerman's Surgical Pathology.
- ii) Modern Surgical Pathology.

**Gulshan Yadav, MD**  
Consultant Pathologist

Report generated at MolQ Laboratory, Gurgaon