Patient Name	MR. RAMAUTAN	Client Name	Shri Balaji Multispeciality	Specimen Received	02/03/2017
Age/Sex	33/M		Hospital- Gurgaon	Specimen Type	Tissue
Patient ID	011703020063	Client Code	MOLQ1269P	Collection Date	02/03/2017
Specimen ID	MOLQ/B-152/17	Ref. Doctor		Report Date	08/03/2017

## SURGICAL PATHOLOGY REPORT

# Herniyal Tissue, Paraumblical Hernia

### DIAGNOSIS

HERNIYAL TISSUE.

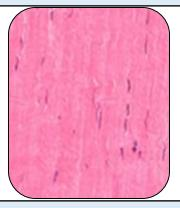

#### **SPECIMEN**

Paraumblical Hernia

GROSS

1) Received multiple fibrofatty tissue pieces 3x3cm and 2x3cm.

### Microscopy

1) Section examined shows mature adipose cells, fibrocollagenous tissue, blood vessels and inflammatory cells.

**Note :** All biopsy specimen will be stored for 15 (fifteen)days, block and slides for 5(five) years only from the time of receipt at the laboratory. No request ,for any of the above ,will be entertained after the due date.

#### Reference

i) Rosai and Ackerman's Surgical Pathology.

ii) Modern Surgical Pathology.

Report generated at MolQ Laboratory, Gurgaon

Gulshan Yadav, MD Consultant Pathologist