

Patient Name	MR.DEEPAK CHAKRAVARTY	Client Name	Lifeaid Wellness Centre	Specimen Received	27/02/2017
Age/Sex	41/M			Specimen Type	Tissue
Patient ID	011702270108	Client Code	MOLQ1476CM	Collection Date	27/02/2017
Specimen ID	MOLQ/B-142/17	Ref. Doctor		Report Date	03/03/2017

SURGICAL PATHOLOGY REPORT

Sebaceous cyst, Cyst Back

DIAGNOSIS

SEBACEOUS CYST.

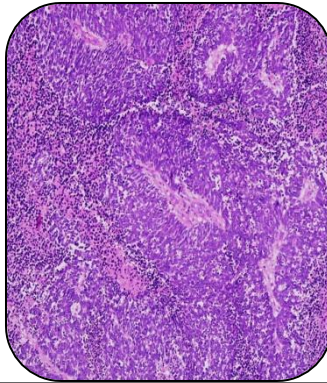

SPECIMEN

Cyst Back

GROSS

- Received 3x4cm fibrofatty tissue piece.

Microscopy

- Section examined shows mature adipose cells, fibrocollagenous tissue, keratin flakes and inflammatory cells.
- No granuloma and no malignanat cells seen.

Note : All biopsy specimen will be stored for 15 (fifteen)days, block and slides for 5(five) years only from the time of receipt at the laboratory. No request ,for any of the above ,will be entertained after the due date.

Reference

- Rosai and Ackerman's Surgical Pathology.
- Modern Surgical Pathology.

Gulshan Yadav, MD
Consultant Pathologist