

<b>Patient Name</b>	MRS. JAISHREE	<b>Client Name</b>	Lifeaid Wellness Centre	<b>Specimen Received</b>	27/02/2017
<b>Age/Sex</b>	58/F	<b>Client Code</b>	MOLQ1476CM	<b>Specimen Type</b>	Tissue
<b>Patient ID</b>	011702270004	<b>Ref. Doctor</b>		<b>Collection Date</b>	27/02/2017
<b>Specimen ID</b>	MOLQ/B-141/17			<b>Report Date</b>	03/03/2017

## SURGICAL PATHOLOGY REPORT

### Cholecystitis , Gall Bladder.

#### DIAGNOSIS

**CHOLECYSTITIS.**

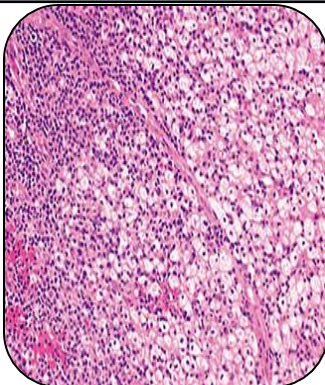

#### SPECIMEN

Gall Bladder.

#### GROSS

- 1) Received 4x2.5cm long gall bladder.
- 2) No stone present.

#### Microscopy

- 1) Section examined shows ulcerative mucosa and Rokitansky-Aschoff sinuses with lymphocytes within fibrocollagenous tissue.

**Note :** All biopsy specimen will be stored for 15 (fifteen) days, block and slides for 5 (five) years only from the time of receipt at the laboratory. No request, for any of the above, will be entertained after the due date.

#### Reference

- i) Rosai and Ackerman's Surgical Pathology.
- ii) Modern Surgical Pathology.

**Gulshan Yadav, MD**  
**Consultant Pathologist**