

Patient Name	Master. HIMANSHU	Client Name	S D Diagnostics	Specimen Received	23/02/2017
Age/Sex	1.6/M	Client Code	MolQ1231P	Specimen Type	Tissue
Patient ID	011702230095	Ref. Doctor	DR. ATUL AHUJA	Collection Date	23/02/2017
Specimen ID	MOLQ/B-133/17			Report Date	28/02/2017

SURGICAL PATHOLOGY REPORT

Hernial Sac , Hernia

DIAGNOSIS

HERNIAL SAC.

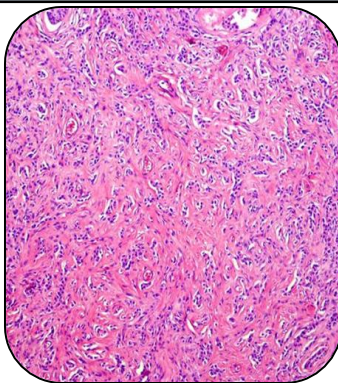

SPECIMEN

Hernia.

GROSS

1) Received 1x1cm greyish white tissue piece.

Microscopy

- 1) Section examined fibrocollagenous tissue, blood vessels , adipose cells and inflammatory cells.
- 2) No granuloma and no malignant cells seen.

Note : All biopsy specimen will be stored for 15 (fifteen)days, block and slides for 5(five) years only from the time of receipt at the laboratory. No request ,for any of the above ,will be entertained after the due date.

Reference

- i) Rosai and Ackerman's Surgical Pathology.
- ii) Modern Surgical Pathology.

Gulshan Yadav, MD
Consultant Pathologist