

Patient Name	Mr. PARVEEN MALIK	Client Name	Navjeevan Hospital (Rohtak)	Specimen Received	21/01/2017
Age/Sex	49/M	Client Code	MOLQ 1297CM	Specimen Type	Tissue
Patient ID	011702210287	Ref. Doctor		Collection Date	21/01/2017
Specimen ID	MOLQ/B-130/17			Report Date	25/01/2017

SURGICAL PATHOLOGY REPORT

Mole , Skin Biopsy.

DIAGNOSIS

MOLE .

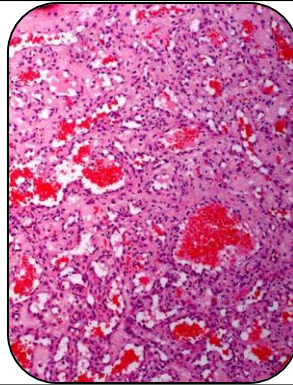

SPECIMEN

Skin Biopsy.

GROSS

- 1) Received 1x1cm two tissue pieces greyish white.

Microscopy

- 1) Section examined shows Squamous lining epithelium having small round nucleus, small blood vessels and fibrocollagenous tissue in the Dermis.
- 2) Mild hyperkeratosis.
- 3) No granuloma and no malignant cells seen.

Note : All biopsy specimen will be stored for 15 (fifteen)days, block and slides for 5(five) years only from the time of receipt at the laboratory. No request ,for any of the above ,will be entertained after the due date.

Reference

- i) Rosai and Ackerman's Surgical Pathology.
- ii) Modern Surgical Pathology.

Gulshan Yadav, MD
Consultant Pathologist