

Patient Name	MRS. PYARI DEVI	Client Name	City Diagnostics	Specimen Received	19/02/2017
Age/Sex	86/F	Client Code	MOLQ1214P	Specimen Type	Tissue
Patient ID	011702190022	Ref. Doctor		Collection Date	19/01/2017
Specimen ID	MOLQ/B-115/17			Report Date	/02/2017

SURGICAL PATHOLOGY REPORT

Cholecystitis with cholelithiasis , Gall Bladder.

DIAGNOSIS

CHOLECYSTITIS WITH CHOLELITHIASIS.

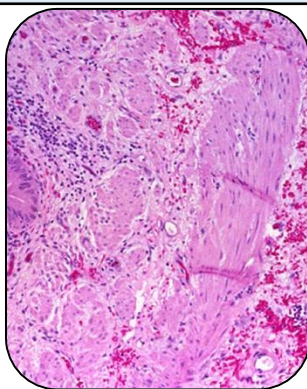

SPECIMEN

Gall Bladder.

GROSS

i) Received 8x3.5cm long gall bladder with multiple stone.

Microscopy

1) Section examined shows ulcerative mucosa and rokitansky aschoff sinus with lymphocyte within fibrocollagenous tissue.

Note : All biopsy specimen will be stored for 15 (fifteen)days, block and slides for 5(five) years only from the time of receipt at the laboratory. No request ,for any of the above ,will be entertained after the due date.

Reference

- i) Rosai and Ackerman's Surgical Pathology.
- ii) Modern Surgical Pathology.

Gulshan Yadav, MD
Consultant Pathologist