

Patient Name	MRS. DILA KUMARI	Client Name	Om Shiv Shakti Clinic	Specimen Received	18/02/2017
Age/Sex	36/F	Client Code	MOLQ1408P	Specimen Type	Tissue
Patient ID	011702180104	Ref. Doctor		Collection Date	18/01/2017
Specimen ID	MOLQ/B-112/17			Report Date	23/02/2017

SURGICAL PATHOLOGY REPORT

Cholecystitis with cholelithiasis , Gall Bladder

DIAGNOSIS

CHOLECYSTITIS WITH CHOLELITHIASIS

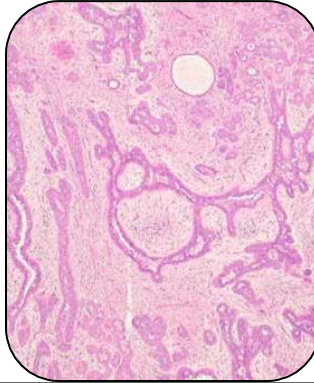

SPECIMEN

Gall Bladder.

GROSS

i) Received 4x2.5cm long gall bladder with stone.

Microscopy

1) Section examined shows ulcerative mucosa and rokitansky aschoff sinus with lymphocyte within fibrocollagenous tissue.

Note : All biopsy specimen will be stored for 15 (fifteen)days, block and slides for 5(five) years only from the time of receipt at the laboratory. No request ,for any of the above ,will be entertained after the due date.

Reference

- i) Rosai and Ackerman's Surgical Pathology.
- ii) Modern Surgical Pathology.

Gulshan Yadav, MD
Consultant Pathologist