

Patient Name	MRS. DEEPAMALA	Client Name	Max Hospital Mohali	Specimen Received	08/02/2017
Age/Sex	47/F	Client Code	Home Collection	Specimen Type	FFPE Tissue
Patient ID	011702080196	Ref. Doctor	Dr Sachin Gupta	Collection Date	08/02/2017
Specimen ID	MOLQ/IHC-01/02/17			Report Date	21/02/2017

IMMUNOHISTOCHEMISTRY REPORT

IHC MARKER

POSITIVE FOR ANDROGEN RECEPTOR EXPRESSION (AR)

H&E; 100X magnification



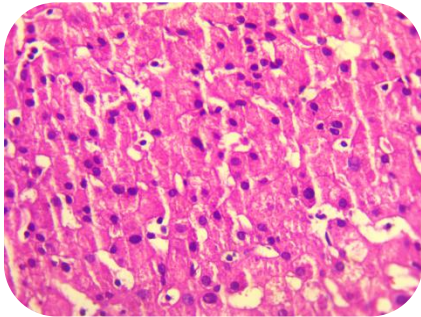

IHC; 100X magnification



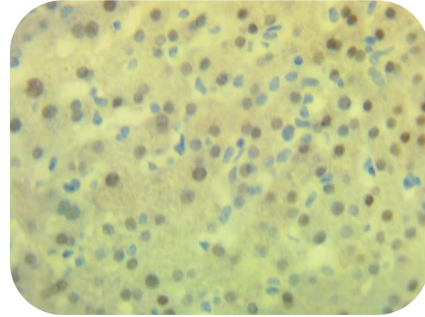

SPECIMEN

FFPE BLOCK

CLINICAL HISTORY

BREAST CANCER

MICROSCOPY

Mixed population for AR staining observed.

20% tumor positive for nuclear staining for Androgen Receptor with the intensity level of 2 (moderate)

40% tumor positive for nuclear staining for Androgen Receptor with the intensity level of 1 (weak)

SCORING METHOD - Semi-quantitative H-score method.

The H-score is given as the sum of the percent staining multiplied by an ordinal value corresponding to the intensity level (0=none, 1=weak, 2=moderate and 3=strong). With four intensity levels, the resulting score ranges from 0 (no staining in the tumor) to 300 (diffuse strong staining of the tumor).

An immunohistochemical H-score <10 was considered as a negative result.

RESULT

H-SCORE >80

REFERENCE

Leo A Niemeier et al., *Modern Pathology* (2010) **23**, 205–212



Gulshan Yadav, MD
Consultant Pathologist

Report generated at MolQ Laboratory, Gurgaon