

Patient Name	MRS. REENU	Client Name	Kriti Hospital	Specimen Received	16/02/2017
Age/Sex	28/F	Client Code	MOLQ1112CM	Specimen Type	Tissue
Patient ID	011702160040	Ref. Doctor	DR. DHARMENDER TOMAR	Collection Date	16/02/2017
Specimen ID	MOLQ/B-107/17			Report Date	19/02/2017

SURGICAL PATHOLOGY REPORT

Acute Appendicitis, Appendix.

DIAGNOSIS

ACUTE APPENDICITIS.

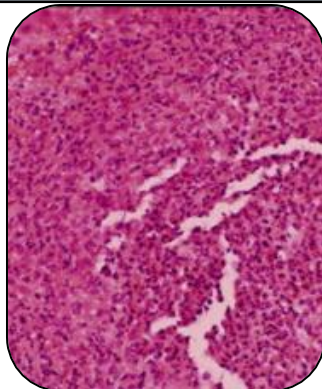

SPECIMEN

Appendix.

GROSS

1) Received 6.5x1cm greyish white tissue piece.

Microscopy

- i) Section examined shows lymphoid follicles with ulcerative mucosa.
- ii) Deeper tissue shows inflammatory infiltrate.

Note : All biopsy specimen will be stored for 15 (fifteen)days, block and slides for 5(five) years only from the time of receipt at the laboratory. No request ,for any of the above ,will be entertained after the due date.

Reference

- i) Rosai and Ackerman's Surgical Pathology.
- ii) Modern Surgical Pathology.

Gulshan Yadav, MD
Consultant Pathologist