

Patient Name	MRS. ANGITA DEVI	Client Name	Multispeciality Hospital- Gurgaon	Specimen Received	14/02/2017
Age/Sex	41/F	Client Code	MOLQ1269P	Specimen Type	Tissue
Patient ID	011702140015	Ref. Doctor		Collection Date	14/02/2017
Specimen ID	MOLQ/B-103/17			Report Date	18/02/2017

SURGICAL PATHOLOGY REPORT

Cholecystitis with Cholelithiasis, Gall Bladder.

DIAGNOSIS

CHOLECYSTITIS WITH CHOLELITHIASIS.

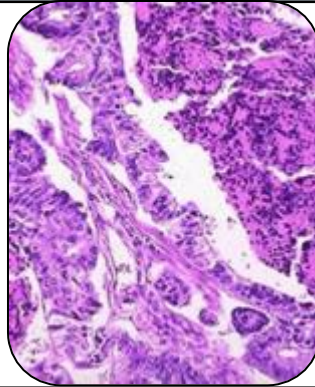

SPECIMEN

Gall Bladder.

GROSS

1) Received 14x4cm long gall bladder with stones with gangrenous wall.

Microscopy

1) Section examined shows ulcerative mucosa and Rokitansky-Aschoff sinuses with lymphocytes within fibrocollagenous tissue.

Note : All biopsy specimens will be stored for 15 (fifteen) days, block and slides for 5 (five) years only from the time of receipt at the laboratory. No request, for any of the above, will be entertained after the due date.

Reference

- i) Rosai and Ackerman's Surgical Pathology.
- ii) Modern Surgical Pathology.

Gulshan Yadav, MD
Consultant Pathologist