

<b>Patient Name</b>	MR.ISHWAR SINGH	<b>Client Name</b>	Vedic Hospital	<b>Specimen Received</b>	09/02/2017
<b>Age/Sex</b>	42/M	<b>Client Code</b>	MOLQ1492CM	<b>Specimen Type</b>	Tissue
<b>Patient ID</b>	011702090010	<b>Ref. Doctor</b>		<b>Collection Date</b>	09/02/2017
<b>Specimen ID</b>	MOLQ/B-92/17			<b>Report Date</b>	16/02/2017

## SURGICAL PATHOLOGY REPORT

### Non specific inflammation, Bladder Mucosa

#### DIAGNOSIS

**NON SPECIFIC INFLAMMATION**

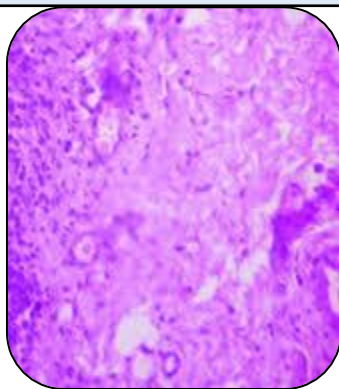

#### SPECIMEN

Bladder Mucosa

#### GROSS

i) Received tiny tissue pieces greyish white

#### Microscopy

- 1) Section examined shows fibrocollagenous tissue with Urothelial lining having small round to oval nucleus and large number of small blood vessels and mononuclear inflammatory cells.
- 2) No granuloma and no malignant cells seen.

**Note :** All biopsy specimen will be stored for 15 (fifteen)days, block and slides for 5(five) years only from the time of receipt at the laboratory. No request ,for any of the above ,will be entertained after the due date.

#### Reference

- i) Rosai and Ackerman's Surgical Pathology.
- ii) Modern Surgical Pathology.

A handwritten signature in black ink, appearing to read 'Gulshan', written over a white rectangular background.

**Gulshan Yadav, MD**  
**Consultant Pathologist**

*Report generated at MolQ Laboratory, Gurgaon*