

Patient Name	MRS. KRISHNA	Client Name	Kamal Hospital and	Specimen Received	04/02/2017
Age/Sex	35/F		Maternity Centre	Specimen Type	Tissue
Patient ID	011702040166	Client Code	MOLQ1329CM	Collection Date	04/02/2017
Specimen ID	MOLQ/B-84/17	Ref. Doctor		Report Date	11/02/2017

SURGICAL PATHOLOGY REPORT

Low grade squamous intraepithelial lesion with chronic cervicitis. Cervical Biopsy.

DIAGNOSIS

LOW GRADE SQUAMOUS INTRAEPITHELIAL LESION WITH CHRONIC CERVICITIS.

ADVICE : Follow up with PAP Smear.

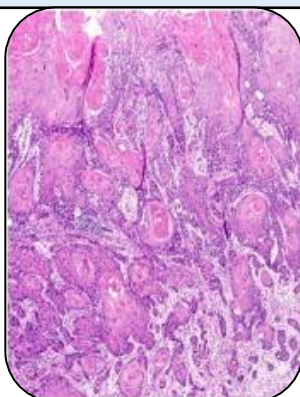

SPECIMEN

Cervical Biopsy.

GROSS

1) Received 1x1cm and 0.5x0.5cm greyish white tissue pieces.

Microscopy

- i) Section examined shows Squamous lining epithelium having small round nucleus.
- ii) Deeper tissue shows fibrocollagenous tissue, blood vessels, endocervical glands and inflammatory cells.
- iii) No granuloma and no malignant cells seen in specimen received.
- iv) Section also shows koilocytes.

Note : All biopsy specimen will be stored for 15 (fifteen)days, block and slides for 5(five) years only from the time of receipt at the laboratory. No request ,for any of the above ,will be entertained after the due date.

Reference

- i) Rosai and Ackerman's Surgical Pathology.
- ii) Modern Surgical Pathology.

Gulshan Yadav, MD
Consultant Pathologist