

Patient Name	Mr. RAKESH	Client Name	Healthcare Diagnostics	Specimen Received	03/02/2017
Age/Sex	24/M	Client Code	MOLQ1410P	Specimen Type	Tissue
Patient ID	011702030109	Ref. Doctor		Collection Date	03/02/2017
Specimen ID	MOLQ/B-80/17			Report Date	11/02/2017

SURGICAL PATHOLOGY REPORT

Benign Hyperkeratotic Lesion, Left Hand Swelling.

DIAGNOSIS

BENIGN HYPERKERATOTIC LESION.



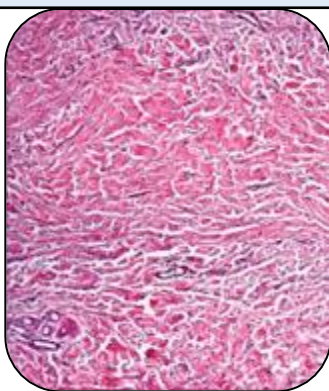

SPECIMEN

Left Hand Swelling.

GROSS

i) Received 3x2cm greyish white tissue pieces.

Microscopy

- 1) Section examined shows Squamous lining epithelium having small round nucleus with mild hyperkeratosis.
- 2) Dermis shows fibrocollagenous tissue, mature adipose cells, hair follicles and inflammatory cells.
- 3) No granuloma and no malignant seen.

Note : All biopsy specimen will be stored for 15 (fifteen)days, block and slides for 5(five) years only from the time of receipt at the laboratory. No request ,for any of the above ,will be entertained after the due date.

Reference

- i) Rosai and Ackerman's Surgical Pathology.
- ii) Modern Surgical Pathology.

Gulshan Yadav, MD
Consultant Pathologist