

<b>Patient Name</b>	MRS. MEHRAJ	<b>Client Name</b>	Ghosh Path Lab	<b>Specimen Received</b>	30/01/2017
<b>Age/Sex</b>	40/F	<b>Client Code</b>	MOLQ1123CM	<b>Specimen Type</b>	Tissue
<b>Patient ID</b>	011701300067	<b>Ref. Doctor</b>	DR. GHOSH PATH	<b>Collection Date</b>	30/01/2017
<b>Specimen ID</b>	MOLQ/B-68/17			<b>Report Date</b>	04/02/2017

## SURGICAL PATHOLOGY REPORT

### Keratogenous cyst, Right Cervical Swelling.

#### DIAGNOSIS

**KERATIGENOUS CYST.**

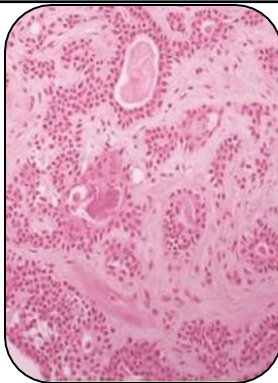

#### SPECIMEN

Right Cervical Swelling.

#### GROSS

- i) Received 3x4cm greyish white tissue piece.
- ii) Cut section shows necrotic material.

#### Microscopy

- 1) Section examined shows keratin flakes , fibrocollagenous tissue.
- 2) No granuloma and no malignant seen.

**Note :** All biopsy specimen will be stored for 15 (fifteen)days, block and slides for 5(five) years only from the time of receipt at the laboratory. No request ,for any of the above ,will be entertained after the due date.

#### Reference

- i) Rosai and Ackerman's Surgical Pathology.
- ii) Modern Surgical Pathology.

**Gulshan Yadav, MD**  
Consultant Pathologist