

Patient Name MR. HAWA SINGH	Client Name Star Hospital	Specimen Received 01/02/2017
Age/Sex 37/M		Specimen Type Tissue
Patient ID 011702010185	Client Code MOLQ1255CM	Collection Date 01/02/2017
Specimen ID MOLQ/B-75/17	Ref. Doctor DR. AJAY KUMAR GUPTA	Report Date 07/02/2017

SURGICAL PATHOLOGY REPORT

Right side Neck Lump.

DIAGNOSIS

NECROTISING GRANULOMATOUS LESION.(TUBERCULAR PATHOLOGY).

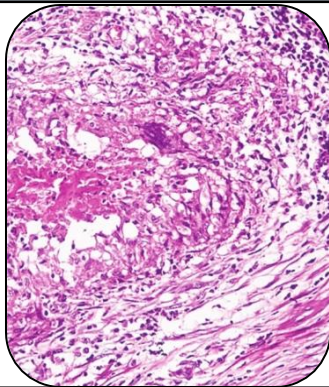

SPECIMEN

Right side Neck Lump.

GROSS

- i) Received 4x3cm long fibrofatty tissue with small Lymphnode.

Microscopy

- 1) Section examined shows well formed epithelioid cells granuloma with caseous necrosis.

Note : All biopsy specimen will be stored for 15 (fifteen)days, block and slides for 5(five) years only from the time of receipt at the laboratory. No request ,for any of the above ,will be entertained after the due date.

Reference

- i) Rosai and Ackerman's Surgical Pathology.
ii) Modern Surgical Pathology.

Gulshan Yadav, MD
Consultant Pathologist