

<b>Patient Name</b>	MRS. ROSHANI DEVI	<b>Client Name</b>	Diagno Care Clinical Lab,	<b>Specimen Received</b>	30/01/2017
<b>Age/Sex</b>	65/F		Tahliwal	<b>Specimen Type</b>	Tissue
<b>Patient ID</b>	011701300027	<b>Client Code</b>	MOLQ1499CM	<b>Collection Date</b>	30/01/2017
<b>Specimen ID</b>	MOLQ/B-66/17	<b>Ref. Doctor</b>	ARYA HOSPITAL	<b>Report Date</b>	04/02/2017

## SURGICAL PATHOLOGY REPORT

? Fibrotic lesion, Neck Swelling.

### DIAGNOSIS

? FIBROTIC LESION.

**ADVICE : - Deeper biopsy is must for confirmative diagnosis(As tissue is very small)**

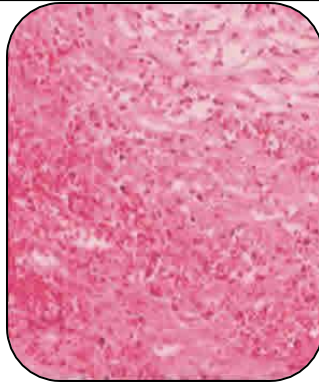

### SPECIMEN

Neck Swelling.

### GROSS

- i) Received multiple very tiny greyish white tissue pieces.

### Microscopy

- 1) Section examined shows a bit of squamous lining epithelium having round to oval nucleus with fibrocollagenous tissue and small blood vessels.

**Note :** All biopsy specimen will be stored for 15 (fifteen)days, block and slides for 5(five) years only from the time of receipt at the laboratory. No request ,for any of the above ,will be entertained after the due date.

### Reference

- i) Rosai and Ackerman's Surgical Pathology.
- ii) Modern Surgical Pathology.

**Gulshan Yadav, MD**  
Consultant Pathologist