

Patient Name MR. JUGAL KISHORE	Client Name Diagno Care Clinical Lab,	Specimen Received 30/01/2017
Age/Sex 48/M	Tahliwal	Specimen Type Tissue
Patient ID 011701300026	Client Code MOLQ1499CM	Collection Date 30/01/2017
Specimen ID MOLQ/B-65/17	Ref. Doctor ARYA HOSPITAL	Report Date 04/02/2017

SURGICAL PATHOLOGY REPORT

Benign Fibrotic Lesion, Infected cyst neck.

DIAGNOSIS

BENIGN FIBROTIC LESION.

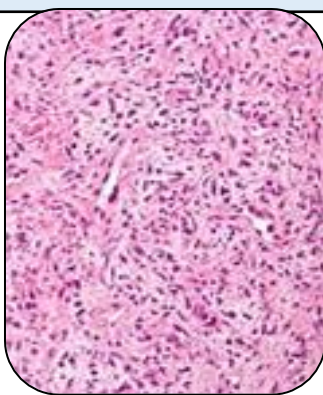

SPECIMEN

Infected cyst neck.

GROSS

- i) Received very tiny greyish white tissue piece.

Microscopy

- 1) Section examined shows fibrocollagenous tissue , blood vessels and mature adipose cells with mononuclear inflammatory cells.
- 2) No granuloma and no malignant cells seen in sample received.

Note : All biopsy specimen will be stored for 15 (fifteen)days, block and slides for 5(five) years only from the time of receipt at the laboratory. No request ,for any of the above ,will be entertained after the due date.

Reference

- i) Rosai and Ackerman's Surgical Pathology.
- ii) Modern Surgical Pathology.

Gulshan Yadav, MD
Consultant Pathologist