

Patient Name	MRS. MANJU	Client Name	Kamal Hospital and Maternity Centre	Specimen Received	27/01/2017
Age/Sex	35/F	Client Code	MOLQ1329CM	Specimen Type	Tissue
Patient ID	011701270113	Ref. Doctor		Collection Date	27/01/2017
Specimen ID	MOLQ/B-62/17			Report Date	03/01/2017

SURGICAL PATHOLOGY REPORT

Cholecystitis with cholelithiasis. Gall Bladder.

DIAGNOSIS

CHOLECYSTITIS WITH CHOLELITHIASIS.

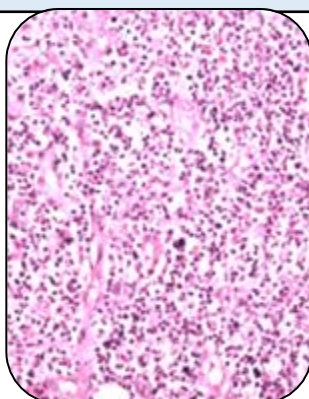

SPECIMEN

Gall Bladder.

GROSS

- 1) Received 8x3.5cm long gall bladder.
- 2) Cut section shows stones.

Microscopy

- i) Section examined shows ulcerative mucosa and rokitansky aschoff sinus with lymphocyte within fibrocollagenous tissue.

Note : All biopsy specimen will be stored for 15 (fifteen)days, block and slides for 5(five) years only from the time of receipt at the laboratory. No request ,for any of the above ,will be entertained after the due date.

Reference

- i) Rosai and Ackerman's Surgical Pathology.
- ii) Modern Surgical Pathology.

Gulshan Yadav, MD
Consultant Pathologist