

Patient Name	MR. MAHESH	Client Name	Atharva Health Group	Specimen Received	22/01/2017
Age/Sex	21/M	Client Code	MOLQ1331P	Specimen Type	Tissue
Patient ID	011701220163	Ref. Doctor		Collection Date	22/01/2017
Specimen ID	MOLQ/B-49/17			Report Date	28/01/2017

SURGICAL PATHOLOGY REPORT

Infected Keratinous Cyst, Swelling Back.

DIAGNOSIS

INFECTED KERATINOUS CYST.

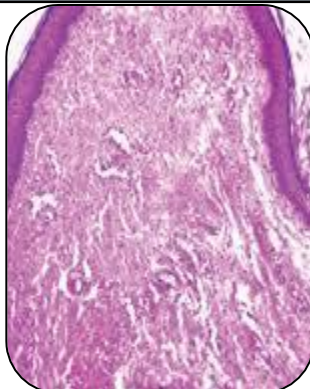

SPECIMEN:
Swelling Back.

GROSS :- Received multiple greyish white tissue piece.

Microscopy

- i) Section examined shows large number of keratin flakes and polymorphs.
- ii) No granuloma and no malignant cell seen.

Note : All biopsy specimen will be stored for 15 (fifteen) days, block and slides for 5 (five) years only from the time of receipt at the laboratory. No request, for any of the above, will be entertained after the due date.

Reference

- i) Rosai and Ackerman's Surgical Pathology.
- ii) Modern Surgical Pathology.

Gulshan Yadav, MD
Consultant Pathologist