

Patient Name	MRS. ASHI	Client Name	Kriti Hospital	Specimen Received	21/01/2017
Age/Sex	20/F	Client Code	MOLQ1112CM	Specimen Type	Tissue
Patient ID	011701210106	Ref. Doctor		Collection Date	21/01/2017
Specimen ID	MOLQ/B-45/17			Report Date	27/01/2017

SURGICAL PATHOLOGY REPORT

Cholecystitis with Cholelithiasis, Gall Bladder.

DIAGNOSIS

CHOLECYSTITIS WITH CHOLELITHIASIS.

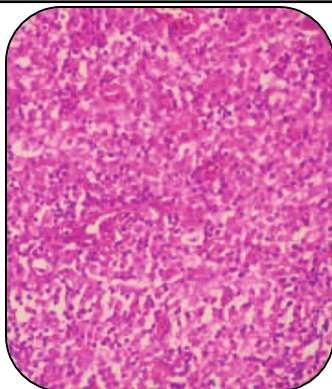

SPECIMEN:

Gall Bladder.

GROSS :

- 1) Received 7x1.5cm long gall bladder.
- 2) Cut section shows stones.

Microscopy

- i) Section examined shows ulcerative mucosa and rokitansky aschoff sinus with lymphocyte within fibrocollagenous tissue.

Note : All biopsy specimen will be stored for 15 (fifteen)days, block and slides for 5(five) years only from the time of receipt at the laboratory. No request ,for any of the above ,will be entertained after the due date.

Reference

- i) Rosai and Ackerman's Surgical Pathology.
- ii) Modern Surgical Pathology.

Gulshan Yadav, MD
Consultant Pathologist