

Patient Name	MR. FURKAN	Client Name	Ghosh Path Lab	Specimen Received	17/01/2017
Age/Sex	12/M	Client Code	MOLQ1123CM	Specimen Type	Tissue
Patient ID	011701170070	Ref. Doctor	DR. GHOSH PATH	Collection Date	17/01/2017
Specimen ID	MOLQ/B-32/17			Report Date	27/01/2017

SURGICAL PATHOLOGY REPORT

Benign Bony Lesion(Osteoma), Proximal Ulna.

DIAGNOSIS

BENIGN BONY LESION(OSTEOMA).

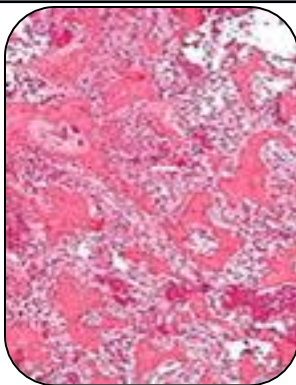

SPECIMEN

Proximal Ulna.

GROSS

i) Received multiple greyish white tissue piece bony hard.

Microscopy

1) Section examined shows bony trabeculae with highly vascularized connective tissue and inflammatory cells.

Note : All biopsy specimen will be stored for 15 (fifteen)days, block and slides for 5(five) years only from the time of receipt at the laboratory. No request ,for any of the above ,will be entertained after the due date.

Reference

- i) Rosai and Ackerman's Surgical Pathology.
- ii) Modern Surgical Pathology.

Gulshan Yadav, MD
Consultant Pathologist