

Patient Name	MRS. JASHNISH KAUR	Client Name	Lall Nursing Home & Maternity Centre	Specimen Received	20/01/2017
Age/Sex	40/F	Client Code	MOLQ1280A	Specimen Type	TISSUE
Patient ID	011701200181	Ref. Doctor	Self	Collection Date	20/01/2017
Specimen ID	MOLQ/B-43/17			Report Date	24/01/2017

SURGICAL PATHOLOGY REPORT

Leiomyoma, Uterine Fibroid.

DIAGNOSIS

LEIOMYOMA.

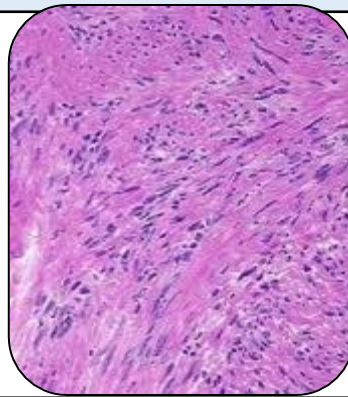

SPECIMEN

Uterine Fibroid.

GROSS

Received 8x6cm large fibroid greyish white tissue.

Microscopy

- I. Section examined shows interlacing muscle bundles with oval shaped small nucleus.
- II. No malignant cells seen.

Reference

- i) Rosai and Ackerman's Surgical Pathology.
- ii) Modern Surgical Pathology.

Gulshan Yadav, MD
Consultant Pathologist