

Patient Name	MR. YAUDHVEER	Client Name	Sai Nath Pathology Lab	Specimen Received	18/01/2017
Age/Sex	16/M	Client Code	MOLQ11189P	Specimen Type	Tissue
Patient ID	011701180112	Ref. Doctor		Collection Date	18/01/2017
Specimen ID	MOLQ/B-37/17			Report Date	24/01/2017

SURGICAL PATHOLOGY REPORT

Acute on Chronic infective Lesion, Lower side of Penis.

DIAGNOSIS

ACUTE ON CHRONIC INFECTIVE LESION.

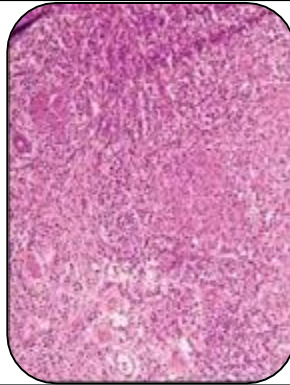

SPECIMEN

Lower side of Penis.

GROSS

- i) Received 1x1cm tiny tissue grayish white.

Microscopy

- 1) Section examined shows squamous lining epithelium having small round to oval nucleus.
- 2) Dermis shows fibrocollagenous tissue, small blood vessels, polymorphs and lymphocytes.
- 3) No malignant and no granuloma seen.

Note : All biopsy specimen will be stored for 15 (fifteen)days, block and slides for 5(five) years only from the time of receipt at the laboratory. No request ,for any of the above ,will be entertained after the due date.

Reference

- i) Rosai and Ackerman's Surgical Pathology.
- ii) Modern Surgical Pathology.

Gulshan Yadav, MD
Consultant Pathologist