

Patient Name	MR. DEEPAK SINGH	Client Name	MolQ Collection Centre,	Specimen Received	05/01/2017
Age/Sex	25/M		UNA	Specimen Type	Tissue
Patient ID	011701060051	Client Code	MOLQ1192P	Collection Date	05/01/2017
Specimen ID	MOLQ/B-13/17	Ref. Doctor	SAI LAB UNA	Report Date	16/01/2017

SURGICAL PATHOLOGY REPORT

Benign mesenchymal lesion , Arm Swelling.

DIAGNOSIS

BENIGN MESENCHYMAL LESION.

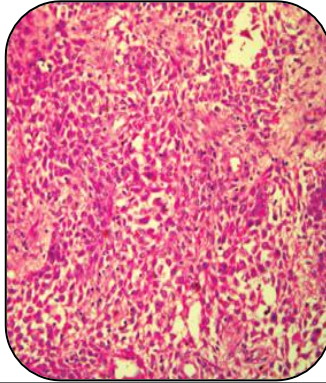

SPECIMEN

Arm Swelling.

GROSS

Received 2x1cm fibrofatty tissue piece.

Microscopy

- I) Section examined shows mature adipose cells fibrocollagenous tissue and blood vessels.
- II) No granuloma and no malignant cells seen.

Note : All biopsy specimen will be stored for 15 (fifteen) days, block and slides for 5 (five) years only from the time of receipt at the laboratory. No request ,for any of the above ,will be entertained after the due date.

Reference

- i) Rosai and Ackerman's Surgical Pathology.
- ii) Modern Surgical Pathology.

Gulshan Yadav, MD
Consultant Pathologist