

Patient Name	MR. HINDU RAM	Client Name	MolQ Collection Centre- V, Ambala	Specimen Received	13/01/2017
Age/Sex	100/M	Client Code	MOLQ1207A	Specimen Type	Tissue
Patient ID	011701130027	Ref. Doctor	AMBALA LAB	Collection Date	13/01/2017
Specimen ID	MOLQ/B-25/17			Report Date	15/01/2017

SURGICAL PATHOLOGY REPORT

Balanoposthitis, Fore Skin.

DIAGNOSIS

BALANOPOSTHITIS.

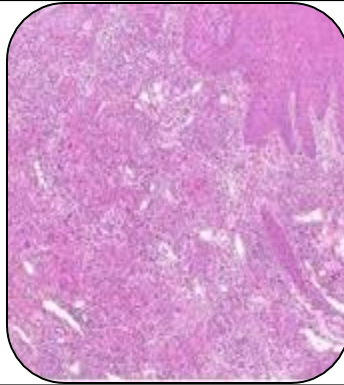

SPECIMEN

Fore Skin.

GROSS

i) Received 5x3cm tissue piece with skin.

Microscopy

- 1) Section examined shows Squamous lining epithelium having round nucleus.
- 2) Deeper tissue shows inflammatory cells, fibrocollagenous tissue, microphages.
- 3) No granuloma seen.

Note : All biopsy specimen will be stored for 15 (fifteen)days, block and slides for 5(five) years only from the time of receipt at the laboratory. No request ,for any of the above ,will be entertained after the due date.

Reference

- i) Rosai and Ackerman's Surgical Pathology.
- ii) Modern Surgical Pathology.

Gulshan Yadav, MD
Consultant Pathologist