Patient Name	Miss. ARIBA	Client Name	Navastha Diagnostics	Specimen Received	12/01/2017
Age/Sex Patient ID	13/F 011701120046	Client Code	MOLO1049P	Specimen Type Collection Date	Tissue 12/01/2017
Specimen ID	MOLQ/B-23/17	Ref. Doctor	Dr. Bhavna S. Popat	Report Date	15/01/2017

SURGICAL PATHOLOGY REPORT

Benign Hyperkeratotic lesion, Wart.

DIAGNOSIS

BENIGN HYPERKERATOTIC LESION.

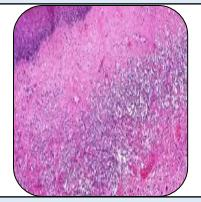

SPECIMEN

GROSS

Wart.

i) Received two tissue pieces 2x1cm and 1x1cm.

Microscopy

- 1) Section examined shows Squamous lining epithelium having round to oval nucleus with hyperkeratosis.
- 2) Dermis shows fibrocollagenous tissue and adnexa.
- 3) No granuloma and no malignant cell seen.

Note : All biopsy specimen will be stored for 15 (fifteen)days, block and slides for 5(five) years only from the time of receipt at the laboratory. No request ,for any of the above ,will be entertained after the due date.

Reference

i) Rosai and Ackerman's Surgical Pathology.

ii) Modern Surgical Pathology.

Report generated at MolQ Laboratory, Gurgaon

Gulshan Yadav, MD Consultant Pathologist