

Patient Name	Mrs. PARVEEN KUMARI	Client Name	Satyam Hospital, MadanPuri	Specimen Received	06/01/2017
Age/Sex	35/F	Client Code	MOLQ1413CM	Specimen Type	Tissue
Patient ID	011701060088	Ref. Doctor		Collection Date	06/01/2017
Specimen ID	MOLQ/B-14/17			Report Date	10/01/2017

SURGICAL PATHOLOGY REPORT

Fallopian tube confirmed and unremarkable, Right fallopian tube.

DIAGNOSIS

FALLOPIAN TUBE CONFIRMED AND UNREMARKABLE.

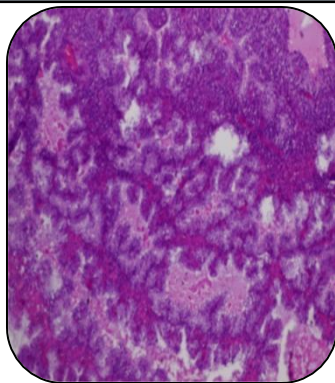

SPECIMEN

Right fallopian tube.

GROSS

i) Received 1x2cm greyish white tissue piece.

Microscopy

1) Section examined shows lining epithelium having cuboidal cells with oval nucleus.

Note : All biopsy specimen will be stored for 15 (fifteen)days, block and slides for 5(five) years only from the time of receipt at the laboratory. No request ,for any of the above ,will be entertained after the due date.

Reference

- i) Rosai and Ackerman's Surgical Pathology.
- ii) Modern Surgical Pathology.

Gulshan Yadav, MD
Consultant Pathologist