

Patient Name	Mr. ANGAD SINGH BEDI	Client Name	Bharti Diagnostic Center	Specimen Received	05/01/2017
Age/Sex	14/M	Client Code	MOLQ1201A	Specimen Type	Tissue
Patient ID	011701050046	Ref. Doctor	DR. R. K. GARG	Collection Date	05/01/2017
Specimen ID	MOLQ/B-09/17			Report Date	11/01/2017

SURGICAL PATHOLOGY REPORT

Left Arm Cyst.

DIAGNOSIS

DERMOID CYST.

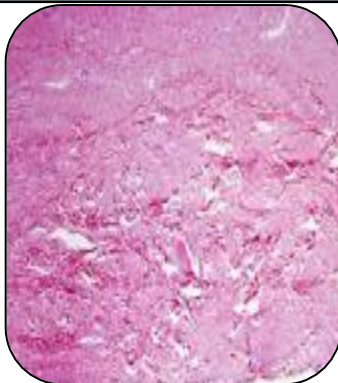

SPECIMEN

Left Arm Cyst.

GROSS

Received 1x2cm greyish white tissue piece.

Microscopy

- I) Section examined shows fibrocollagenous tissue having oval nucleus with muscle bundle, blood vessels and mature adipose cells.
- II) No granuloma and no malignant cell seen.

Note : All biopsy specimen will be stored for 15 (fifteen)days, block and slides for 5(five) years only from the time of receipt at the laboratory. No request ,for any of the above ,will be entertained after the due date.

Reference

- i) Rosai and Ackerman's Surgical Pathology.
- ii) Modern Surgical Pathology.

Gulshan Yadav, MD
Consultant Pathologist