Patient Name	MR. MUBARAK	Client Name	Ghosh Path Lab	Specimen Received	27/12/2016
Age/Sex	50/M			Specimen Type	Tissue
Patient ID	011612270041	Client Code	MOLQ1123CM	Collection Date	27/12/2016
Specimen ID	MOLQ/B-858/16	Ref. Doctor	DR. GHOSH	Report Date	07/01/2017

SURGICAL PATHOLOGY REPORT

Lymphnode.

DIAGNOSIS

Necrotising lymphadenitis (No cellular details seen due to Autolyzed tissue, so kindly correlate with the clinical findings).

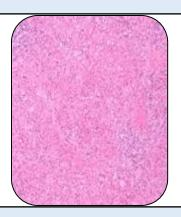

SPECIMEN

Lymphnode.

GROSS

Received Autolyzed tissue 1x1cm greyish white.

Microscopy

- Section examined shows autolytic changes with capsule and scattered small lymphocytes.
- No granuloma seen no malignant cell seen.

Note: All biopsy specimen will be stored for 15 (fifteen)days, block and slides for 5(five) years only from the time of receipt at the laboratory. No request ,for any of the above ,will be entertained after the due date.

Reference

- i) Rosai and Ackerman's Surgical Pathology.
- ii) Modern Surgical Pathology.

Report generated at MolQ Laboratory, Gurgaon

Gulshan Yadav, MD **Consultant Pathologist**