

Patient Name	MRS. PINKI	Client Name	Advanta Super Speciality Hospital (Rohtak)	Specimen Received	21/12/2016
Age/Sex	32/F	Client Code	MOLQ1299CM	Specimen Type	Tissue
Patient ID	011612210191	Ref. Doctor		Collection Date	21/12/2016
Specimen ID	MOLQ/B-840/16			Report Date	03/01/2017

SURGICAL PATHOLOGY REPORT

Non specific inflammation with granulation tissue, Heal ends of cholectomy.

DIAGNOSIS

NON SPECIFIC INFLAMMATION WITH GRANULATION TISSUE.



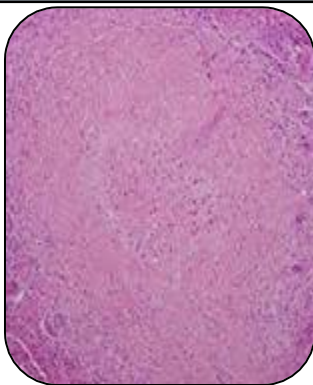

SPECIMEN

Heal ends of cholectomy.

GROSS

- i) Received 5x3cm tissue piece with greyish white tissue piece with cholectomy and no growth found grossly.

Microscopy

- 1) Section examined shows mucosal lining epithelium having columnar cells with small round nucleus and vacuoles.
- 2) Sub mucosa shows sub mucosal glands.
- 3) Mononuclear inflammatory cells, lymphoid, follicles with muscle bundles and blood vessels.

Note : All biopsy specimen will be stored for 15 (fifteen)days, block and slides for 5(five) years only from the time of receipt at the laboratory. No request ,for any of the above ,will be entertained after the due date.

Reference

- i) Rosai and Ackerman's Surgical Pathology.
- ii) Modern Surgical Pathology.

**Gulshan Yadav, MD
Consultant Pathologist**