

Patient Name	Dr. POOJA	Client Name	Star Hospital	Specimen Received	20/12/2016
Age/Sex	25/F	Client Code	MOLQ1255CM	Specimen Type	Tissue
Patient ID	011612200138	Ref. Doctor	DR. DEEP SHIKHA	Collection Date	20/12/2016
Specimen ID	MOLQ/B-836/16			Report Date	23/12/2016

SURGICAL PATHOLOGY REPORT

Right Ectopic pregnancy.

DIAGNOSIS

TUBAL ECTOPIC PREGNANCY.



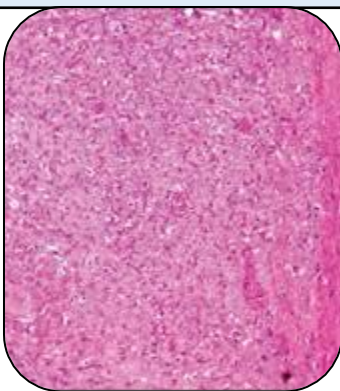

SPECIMEN

Right Ectopic pregnancy.

GROSS

i) Received 3x2cm greyish white tissue with blood clot.

Microscopy

1) Section examined shows tubal lining epithelium with blood clot and trophoblastic cells..

Note : All biopsy specimen will be stored for 15 (fifteen)days, block and slides for 5(five) years only from the time of receipt at the laboratory. No request ,for any of the above ,will be entertained after the due date.

Reference

- i) Rosai and Ackerman's Surgical Pathology.
- ii) Modern Surgical Pathology.

Gulshan Yadav, MD
Consultant Pathologist