Patient Name Age/Sex	MISS. SAKSHI 20/F	Client Name	Brijanand Path Lab	Specimen Received Specimen Type	20/12/2016 Tissue
Patient ID	011612200131	Client Code	MOLQ1133P	Collection Date	20/12/2016
Specimen ID	MOLQ/B-834/16	Ref. Doctor		Report Date	23/12/2016

SURGICAL PATHOLOGY REPORT

Shedding endometrium, Product of conception.

DIAGNOSIS

SHEDDING ENDOMETRIUM.

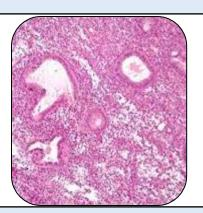

SPECIMEN

Product of conception.

GROSS

i) Received 5x3cm greyish white tissue pieces.

Microscopy

- 1) Section examined shows tortuous endometrial glands lining by tall columnar cells with vacuoles.
- Stroma shows lymphocytes and RBC.
- 3) No viable chorionic villi/trophoblastic cells seen.

Note: All biopsy specimen will be stored for 15 (fifteen)days, block and slides for 5(five) years only from the time of receipt at the laboratory. No request ,for any of the above ,will be entertained after the due date.

Reference

- i) Rosai and Ackerman's Surgical Pathology.
- ii) Modern Surgical Pathology.

Report generated at MolQ Laboratory, Gurgaon

Gulshan Yadav, MD Consultant Pathologist