

Patient Name	MR. AJAY	Client Name	Arya Diagnostic Centre, New Delhi	Specimen Received	18/12/2016
Age/Sex	29/M	Client Code	MOLQ1386P	Specimen Type	Tissue
Patient ID	011612180113	Ref. Doctor		Collection Date	18/12/2016
Specimen ID	MOLQ/B-827/16			Report Date	23/12/2016

SURGICAL PATHOLOGY REPORT

Lower lip inner surface.

DIAGNOSIS

NON SPECIFIC INFLAMMATION.

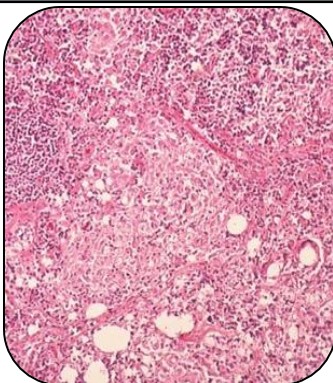

SPECIMEN

Lower lip inner surface.

GROSS

i) Received Autolyzed tissue 0.5x0.5cm greyish white tissue piece.

Microscopy

- 1) Section examined shows Squamous lining epithelium with round nucleus and perakerotosis.
- 2) Deeper tissue shows fibrocollagenous tissue with inflammatory cells and blood vessels.
- 3) No granuloma and no malignant seen.

Note : All biopsy specimen will be stored for 15 (fifteen)days, block and slides for 5(five) years only from the time of receipt at the laboratory. No request ,for any of the above ,will be entertained after the due date.

Reference

- i) Rosai and Ackerman's Surgical Pathology.
- ii) Modern Surgical Pathology.

Gulshan Yadav, MD
Consultant Pathologist