

Patient Name	MRS. PRIYANKA	Client Name	Advanta Super Speciality Hospital (Rohtak)	Specimen Received	17/12/2016
Age/Sex	22/M	Client Code	MOLQ1299CM	Specimen Type	Tissue
Patient ID	011612170110	Ref. Doctor		Collection Date	17/12/2016
Specimen ID	MOLQ/B-822/16			Report Date	22/12/2016

SURGICAL PATHOLOGY REPORT

Lipoma.

DIAGNOSIS

LIPOMA.

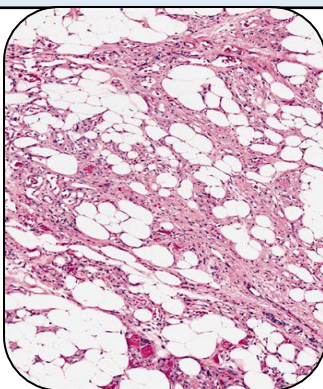

SPECIMEN

Lipoma.

GROSS

- i) Received multiple greyish white tissue pieces fibrofatty.

Microscopy

- 1) Section examined shows mature adipose cells, fibrocollagenous tissue and blood vessels.
- 2) No granuloma and no malignant seen.

Note : All biopsy specimen will be stored for 15 (fifteen)days, block and slides for 5(five) years only from the time of receipt at the laboratory. No request ,for any of the above ,will be entertained after the due date.

Reference

- i) Rosai and Ackerman's Surgical Pathology.
- ii) Modern Surgical Pathology.

A handwritten signature in black ink, appearing to read 'Gulshan', written over a white rectangular background.

Gulshan Yadav, MD
Consultant Pathologist