

Patient Name	MRS. TAPUSI	Client Name	Multispeciality Hospital- Gurgaon	Specimen Received	12/12/2016
Age/Sex	28/F	Client Code	MOLQ1269P	Specimen Type	Tissue
Patient ID	011612120093	Ref. Doctor		Collection Date	12/12/2016
Specimen ID	MOLQ/B-809/16			Report Date	18/12/2016

SURGICAL PATHOLOGY REPORT

Retained POC.

DIAGNOSIS

PRODUCT OF CONCEPTION.

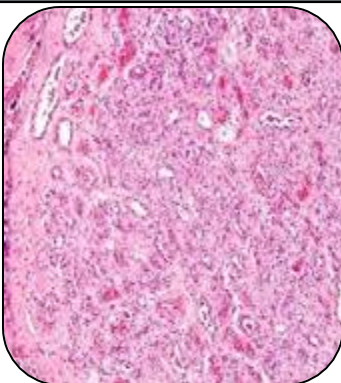

SPECIMEN

Retained POC.

GROSS

i) Received 4x3.5cm tissue peices with blood clot.

Microscopy

1) Section examined shows trophoblastic cells with blood clot and with dystrophic calcification.

Note : All biopsy specimen will be stored for 15 (fifteen)days, block and slides for 5(five) years only from the time of receipt at the laboratory. No request ,for any of the above ,will be entertained after the due date.

Reference

- i) Rosai and Ackerman's Surgical Pathology.
- ii) Modern Surgical Pathology.

Gulshan Yadav, MD
Consultant Pathologist

Report generated at MolQ Laboratory, Gurgaon