

Patient Name	MR. MANISH KUMAR	Client Name	Dhanwantri X-Ray Lab	Specimen Received	11/12/2016
Age/Sex	42/M			Specimen Type	Tissue
Patient ID	0 11612110080	Client Code	MOLQ1193CW	Collection Date	11/12/2016
Specimen ID	MOLQ/B-807/16	Ref. Doctor	DR. RAHUL KASHYAP	Report Date	17/12/2016

SURGICAL PATHOLOGY REPORT

Benign Keratocyst, Cyst.

DIAGNOSIS

BENIGN KERATOCYST.

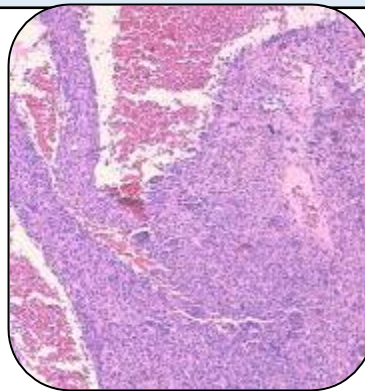

SPECIMEN

Cyst.

GROSS

i) Received autolysed tissue 1x2cm cystic tissue piece.

Microscopy

- 1) Section examined shows Squamous lining epithelium with small round to oval nucleus and muscle bundles with fibrocollagenous tissue.
- 2) No granuloma no malignant cell seen.

Reference

- i) Rosai and Ackerman's Surgical Pathology.
- ii) Modern Surgical Pathology.

Gulshan Yadav, MD
Consultant Pathologist