

<b>Patient Name</b>	Mrs. SIMRANJEET KAUR	<b>Client Name</b>	Star Hospital	<b>Specimen Received</b>	06/12/2016
<b>Age/Sex</b>	32/F	<b>Client Code</b>	MOLQ1255CM	<b>Specimen Type</b>	Tissue
<b>Patient ID</b>	011612060154	<b>Ref. Doctor</b>	DR. SABRISH JAYA KUMAR	<b>Collection Date</b>	06/12/2016
<b>Specimen ID</b>	MOLQ/B-798/16			<b>Report Date</b>	11/12/2016

## SURGICAL PATHOLOGY REPORT

### Leiomyoma, Fibroid.

#### DIAGNOSIS

**LEIOMYOMA.**

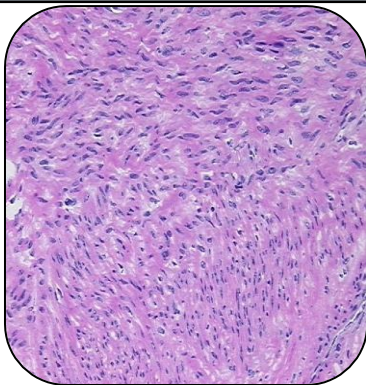

#### SPECIMEN

Fibroid.

#### GROSS

i) Received 3x2cm greyish white tissue piece and capsulated globular .

#### Microscopy

- 1) Section examined shows interlacing muscle bundle having round to oval nucleus.
- 2) No malignant cell seen.

**Note :** All biopsy specimen will be stored for 15 (fifteen)days, block and slides for 5(five) years only from the time of receipt at the laboratory. No request ,for any of the above ,will be entertained after the due date.

#### Reference

- i) Rosai and Ackerman's Surgical Pathology.
- ii) Modern Surgical Pathology.

**Gulshan Yadav, MD**  
Consultant Pathologist