

Patient Name	Miss. SHAMA	Client Name	Pathdrug	Specimen Received	01/12/2016
Age/Sex	11/F	Client Code	MOLQ1234A	Specimen Type	Tissue
Patient ID	011612010003	Ref. Doctor	DR. D K Gupta	Collection Date	01/12/2016
Specimen ID	MOLQ/B-782/16			Report Date	10/12/2016

SURGICAL PATHOLOGY REPORT

Bronchogenic subcutaneous Cyst, Excised sinus.

DIAGNOSIS

BRONCHOGENIC SUBCUTANEOUS CYST.

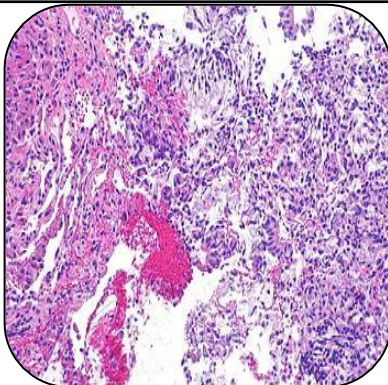

SPECIMEN

Excised sinus.

GROSS

Received 1x2cm greyish white tissue piece.

Microscopy

- 1) Section examined shows ulcerated Squamous lining epithelium having small round nucleus.
- 2) Deeper tissue shows fibrocollagenous tissue.
- 3) Section shows follicles having small round nucleus with mononuclear inflammatory cells in between.
- 4) No granuloma and no malignant seen.

Reference

- i) Rosai and Ackerman's Surgical Pathology.
- ii) Modern Surgical Pathology.

Gulshan Yadav, MD
Consultant Pathologist