

Patient Name	MRS. GIAN MATI	Client Name	Navastha Diagnostics	Specimen Received	30/11/2016
Age/Sex	44/F	Client Code	MOLQ1049P	Specimen Type	Tissue
Patient ID	0116111300108	Ref. Doctor		Collection Date	30/11/2016
Specimen ID	MOLQ/B-781/16			Report Date	07/12/2016

SURGICAL PATHOLOGY REPORT

Chronic Cervicitis with Leiomyoma, Uterus with Cervix.

DIAGNOSIS

CHRONIC CERVICITIS WITH LEIOMYOMA.

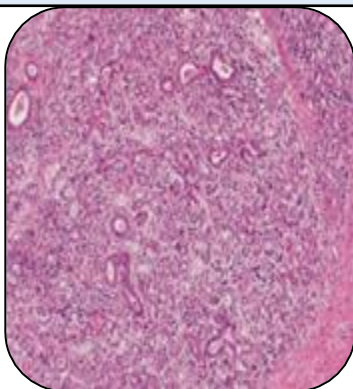

SPECIMEN

Uterus with cervix.

GROSS

i) Received 11x7cm long uterus with cervix with fibroid.

Microscopy

- 1) Section examined shows small endometrial glands in proliferative phase.
- 2) Myometrium is unremarkable .
- 3) Fibroid shows interlacing muscle bundles.
- 4) Cervix shows squamous lining epithelium with mononuclear inflammatory cells.

Note : All biopsy specimen will be stored for 15 (fifteen)days, block and slides for 5(five) years only from the time of receipt at the laboratory. No request ,for any of the above ,will be entertained after the due date.

Reference

- i) Rosai and Ackerman's Surgical Pathology.
- ii) Modern Surgical Pathology.

Gulshan Yadav, MD
Consultant Pathologist