

Patient Name	MRS. PUSHPA	Client Name	Advanta Super Speciality Hospital (Rohtak)	Specimen Received	25/11/2016
Age/Sex	39/F	Client Code	MOLQ1299CM	Specimen Type	Tissue
Patient ID	011611250182	Ref. Doctor		Collection Date	25/11/2016
Specimen ID	MOLQ/B-778/16			Report Date	03/12/2016

SURGICAL PATHOLOGY REPORT

Simple Hyperplasia without atypia, Endometrial curettage.

DIAGNOSIS

SIMPLE HYPERPLASIA WITHOUT ATYPIA.

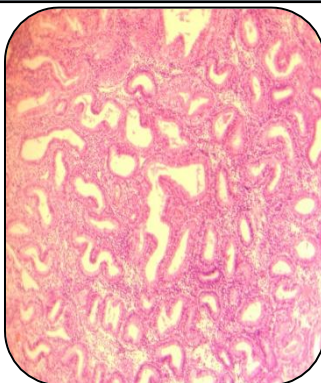

SPECIMEN

Endometrial curettage.

GROSS

- i) Received multiple greyish white tissue pieces.

Microscopy

- 1) Section examined shows small endometrial glands having cuboidal epithelium with small round nucleus with cystically dilated glands.
- 2) Stroma shows mononuclear inflammatory cells.
- 3) No atypical cell seen.

Note : All biopsy specimen will be stored for 15 (fifteen)days, block and slides for 5(five) years only from the time of receipt at the laboratory. No request ,for any of the above ,will be entertained after the due date.

Reference

- i) Rosai and Ackerman's Surgical Pathology.
- ii) Modern Surgical Pathology.

Gulshan Yadav, MD
Consultant Pathologist