

<b>Patient Name</b>	MRS. ANURADHA	<b>Client Name</b>	Star Hospital	<b>Specimen Received</b>	20/11/2016
<b>Age/Sex</b>	32/F	<b>Client Code</b>	MOLQ1255CM	<b>Specimen Type</b>	Tissue
<b>Patient ID</b>	011611200104	<b>Ref. Doctor</b>		<b>Collection Date</b>	20/11/2016
<b>Specimen ID</b>	MOLQ/B-763A/16			<b>Report Date</b>	30/11/2016

## SURGICAL PATHOLOGY REPORT

### Benign Breast Lesion (fibroadenoma), Left Breast Lump.

#### DIAGNOSIS

**BENIGN BREAST LESION (FIBROADENOMA).**



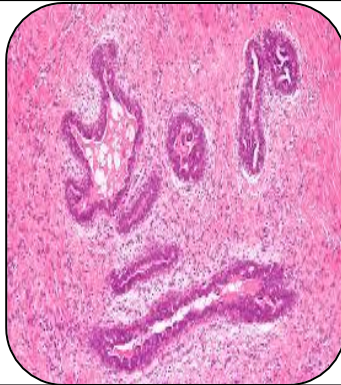

#### SPECIMEN

Left Breast Lump.

#### GROSS

i) Received 1x2cm greyish white tissue piece.

#### Microscopy

- 1) Section examined shows autolytic changes in the ductal cells having epithelial cells with small round nucleus in large number of fibrocollagenous tissue.
- 2) No malignant and no granuloma seen.

**Note :** All biopsy specimen will be stored for 15 (fifteen)days, block and slides for 5(five) years only from the time of receipt at the laboratory. No request ,for any of the above ,will be entertained after the due date.

#### Reference

- i) Rosai and Ackerman's Surgical Pathology.
- ii) Modern Surgical Pathology.

**Gulshan Yadav, MD**  
Consultant Pathologist