

<b>Patient Name</b>	MRS. RAMAVATI	<b>Client Name</b>	Lifeaid Wellness Centre	<b>Specimen Received</b>	15/11/2016
<b>Age/Sex</b>	45/F	<b>Client Code</b>	MOLQ1476CM	<b>Specimen Type</b>	Tissue
<b>Patient ID</b>	011611150040	<b>Ref. Doctor</b>		<b>Collection Date</b>	15/11/2016
<b>Specimen ID</b>	MOLQ/B-748/16			<b>Report Date</b>	22/11/2016

## SURGICAL PATHOLOGY REPORT

### Endocervical polyp.

#### DIAGNOSIS

**ENDOCERVICAL POLYP.**

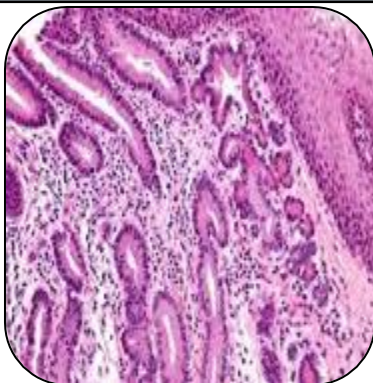

#### SPECIMEN

Endocervical polyp.

#### GROSS

i) Received 2 tiny tissue pieces greyish white 0.5x1cm.

#### Microscopy

i) Section examined shows small endometrium glands having epithelial cells with small round nucleus with few broken endocervical cells and mononuclear endometrial Stroma.

**Note :** All biopsy specimen will be stored for 15 (fifteen)days, block and slides for 5(five) years only from the time of receipt at the laboratory. No request ,for any of the above ,will be entertained after the due date.

#### Reference

- i) Rosai and Ackerman's Surgical Pathology.
- ii) Modern Surgical Pathology.

A handwritten signature in black ink, appearing to read 'Gulshan', written over a white rectangular background.

**Gulshan Yadav, MD**  
**Consultant Pathologist**