

Patient Name	MRS. MUKESH	Client Name	RLC Path Lab (Gobind Hospital)	Specimen Received	13/11/2016
Age/Sex	29/F	Client Code	MOLQ1232P	Specimen Type	Tissue
Patient ID	011611130035	Ref. Doctor		Collection Date	13/11/2016
Specimen ID	MOLQ/B-744/16			Report Date	21/11/2016

SURGICAL PATHOLOGY REPORT

Skin Tag, Vaginal Polyp.

DIAGNOSIS

SKIN TAG.

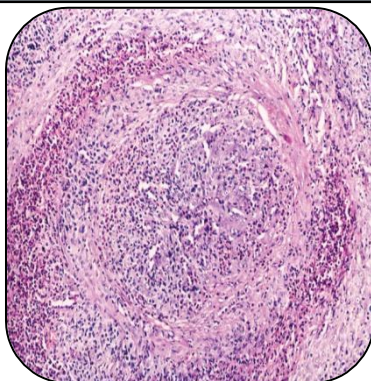

SPECIMEN

Vaginal polyp.

GROSS

i) Received 1x2cm greyish white tissue piece with skin.

Microscopy

- i) Section examined shows Squamous lining epithelium having small round nucleus.
- ii) Dermis shows fibrocollagenous tissue and blood vessels.

Note : All biopsy specimen will be stored for 15 (fifteen)days, block and slides for 5(five) years only from the time of receipt at the laboratory. No request ,for any of the above ,will be entertained after the due date.

Reference

- i) Rosai and Ackerman's Surgical Pathology.
- ii) Modern Surgical Pathology.

Gulshan Yadav, MD
Consultant Pathologist