

Patient Name	Miss. RITA AIMA	Client Name	Lifeaid Wellness Centre	Specimen Received	12/11/2016
Age/Sex	17/F	Client Code	MOLQ1476CM	Specimen Type	Tissue
Patient ID	011611120133	Ref. Doctor		Collection Date	12/11/2016
Specimen ID	MOLQ/B-743/16			Report Date	20/11/2016

SURGICAL PATHOLOGY REPORT

Hyperkeratotic lesion, Swelling Head.

DIAGNOSIS

HYPERKERATOTIC LESION.

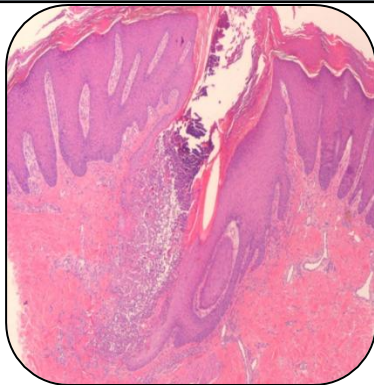

SPECIMEN

Swelling Head.

GROSS

i) Received 2x3cm greyish white tissue piece.

Microscopy

- i) Section examined shows Squamous lining epithelium with hyperkeratosis and parakeratosis with mononuclear inflammatory cells, blood vessels.
- ii) Epithelial cells shows melanin pigment.

Note : All biopsy specimen will be stored for 15 (fifteen)days, block and slides for 5(five) years only from the time of receipt at the laboratory. No request ,for any of the above ,will be entertained after the due date.

Reference

- i) Rosai and Ackerman's Surgical Pathology.
- ii) Modern Surgical Pathology.

Gulshan Yadav, MD
Consultant Pathologist